Prepare to progress

Remove barriers to wound healing with IODOSORB^{\$}

Smith-Nephew

Helping you get **CLOSER TO ZERO**^o delay in wound healing

The burden of managing chronic wounds is increasing^{1,2} When wound healing stalls, patients experience lower quality of life and healthcare system costs increase¹

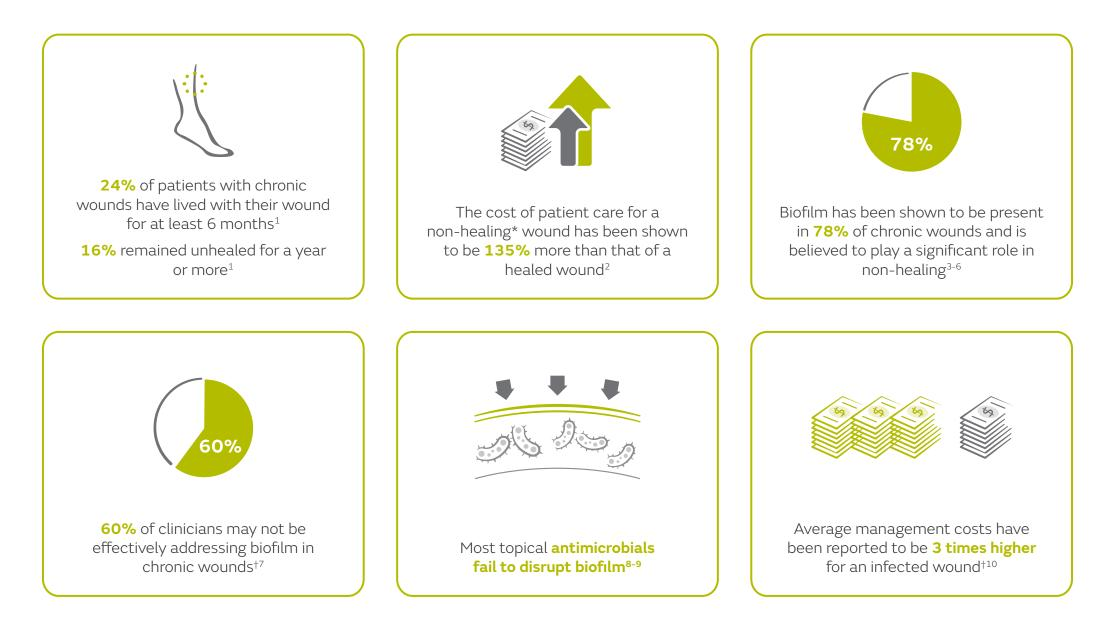

IODOSORB^{\early} helps remove barriers to effective wound healing

Prepare the wound to progress to closure

IODOSORB is indicated for use in chronic and infected wounds where bioburden is a barrier to healing.

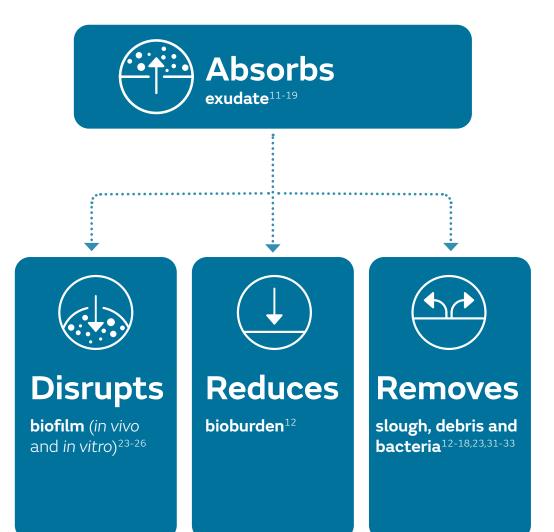

Removing barriers to healing through smart bead technology

IODOSORB⁶ is a dual-action wound management product that offers the benefits of a broad-spectrum, sustained-activity antimicrobial agent^{29,30,34} in combination with desloughing and fluid-handling properties,¹² making it effective against biofilm in vitro and in vivo.^{8,24-26}

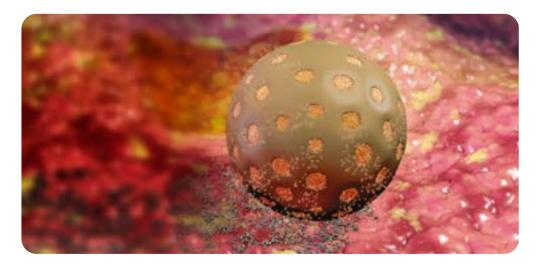

IODOSORB is a unique antimicrobial agent made of cadexomer 'smart' micro-beads: spherical starch structures loaded with 0.9% elemental iodine.

The iodine is physically bound to the bead and provides sustained release when the bead comes into contact with wound fluid. $^{\rm 35-37}$

IODOSORB changes from brown to yellow / white as the iodine is exhausted ³⁸⁻⁴⁰



Dressing change required



IODOSORB beads absorb exudate^{17,20-22}



Beads swell and absorb slough and debris^{12-17,31,32} including bacteria^{23,33}



Bonds break internally and iodine bound to bead is released in sustained manner³⁵⁻³⁷

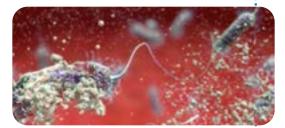

IODOSORB provides rapid and sustained, broad spectrum antimicrobial efficacy, including **MRSA**^{29,30}

Anti-biofilm mode of action **Dual-action wound management disrupts biofilm and kills bacteria with exposed iodine**^{23,24,26}

Once the cadexomer beads are able to breach the biofilmspecific matrix, the iodine can subsequently kill the exposed bacteria within the biofilm community.²³



As cadexomer iodine beads swell they can dehydrate and disrupt biofilm matrix²³ and absorb bacteria^{23,33} and debris.^{12-17,31,32}

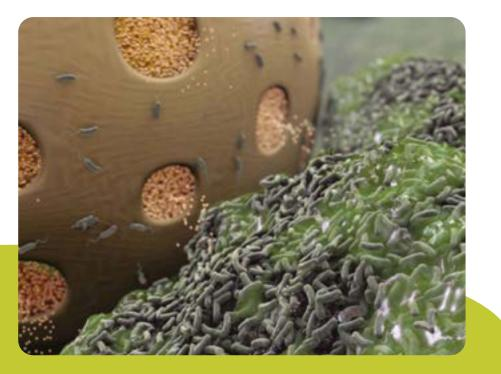

Proven to remove barriers to healing Clinically relevant effectiveness against biofilm

Superior effect of IODOSORB[◊] against *in vitro* and in animal biofilm models compared to Aquacel[™] Ag+^{24,41,42}

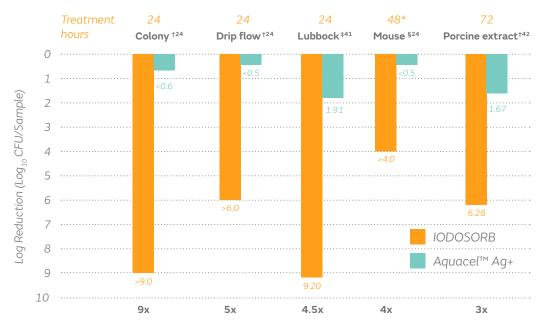

Verified to disrupt mature biofilm at 72 hrs compared to Prontosan[™] wound cleanser⁸

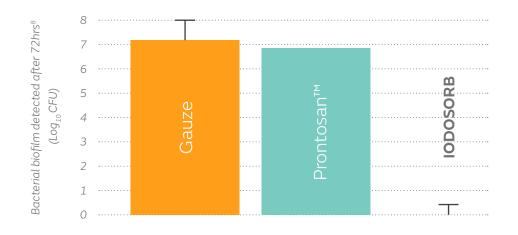

Biofilm reduction in 65% of patients

IODOSORB shown in vivo to clinically reduce biofilm bacteria in non-healing DFUs²⁶

ignificant reduction in biofilm numbers in 11/17 FU patients compared to baseline (p=0.02)²⁶

Prepare to progress

IODOSORB⁶ generates higher healing rates than standard care in venous leg ulcers.⁴³

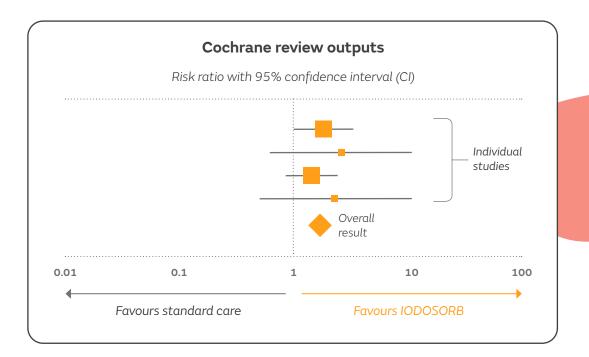

A meta-analysis of RCT's highlights the faster healing outcomes using **IODOSORB** compared to standard care.⁴³ IODOSORB was the only topical preparation included in this analysis that demonstrated evidence supporting its use in the treatment of VLUs.⁴³

Helping to reduce healthcare costs⁴⁴

Estimated total costs per patient per year of using IODOSORB in addition to standard care versus standard care alone⁴⁴

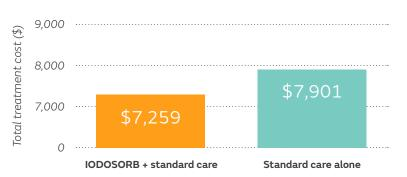

\$643usd

Estimated cost saving per patient per year

Reduce healthcare costs through effective decision making

We understand your priority is to identify and manage barriers to healing, allowing the wound to progress to closure.

> The International Consensus 2012 recommends using antimicrobial dressings for two weeks initially before re-assessment and a decision to stop or continue use.⁴⁵

A pathway to guide appropriate treatment of local infection and biofilm

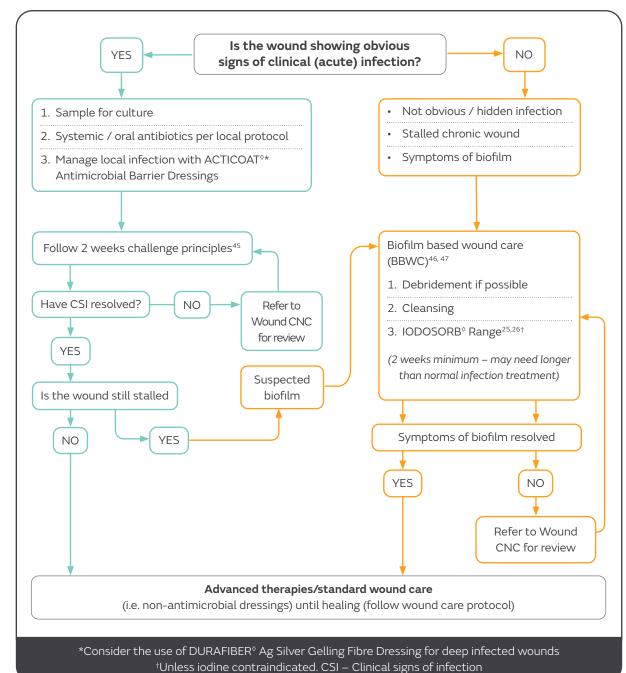

Effective decision-making, early intervention and appropriate use of antimicrobials are essential to address infection and biofilms reducing healthcare costs.⁴⁵⁻⁴⁷

Prepare to progress⁴⁸

Non-surgical management of a deep DFU with persistent chronic infection

Week 1

Step 1: Patient and wound assessment

- Full medical history and visual observations were performed (Image A)
- Patient was provided with lower limb compression therapy on the left leg and a postoperative shoe

Step 2: Identification

- Tissue biopsy identified MRSA
- SEM of tissue punch biopsy confirmed biofilm presence (Image B)

Step 3: T.I.M.E. - Tissue

 Aggressive scalpel debridement to remove non-viable infected tissue twice weekly at the HRFS and once weekly by community nursing

Step 4: T.I.M.E. - Infection

- Wound cleansing immediately after debridement: 15 min with chlorhexidine and cetrimide
- IODOSORB^o Ointment was left in place for up to 2 days during each application
- Oral antibiotics were continued

Step 5: T.I.M.E. - Moisture balance

 ALLEVYN^o NON-ADHESIVE Dressing was applied as a secondary dressing to control excess exudate

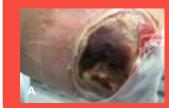



Week 2

Wound monitoring and reassessment

- Clinical signs of biofilm infection were improving and SEM confirmed biofilm reduction (Image C)



- Ongoing aggressive treatment was still required
 Continued Week 1 wound
- Continued Week I wound care regime with two debridements at the HRFS, cleansing with chlorhexidine and cetrimide and application of IODOSORB Ointment

Week 6

Step 6: T.I.M.E. - Edge of wound

 Observation and tissue biopsy showed improvements in wound bed:

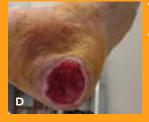

- Ongoing aggressive treatment
 was still required
- Continued Week 1 wound care regime with two debridements at the HRFS, cleansing with chlorhexidine and cetrimide and application of IODOSORB Ointment

Week 12

Wound monitoring and reassessment

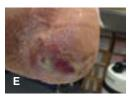

- DFU was epithelialising and close to closure (Image E)
- ALLEVYN NON-ADHESIVE Dressing was used in combination with compression garments for oedema control

Week 14

Wound monitoring and reassessment

DFU had healed

Visit our website to find out more

Abbreviations: HRFS = high risk foot service; SEM = scanning electron microscopy.

All images provided courtesy of Dr. Matthew Malone and Ms. Saskia Schwarzer.

A multi-therapy approach using our T.I.M.E portfolio

Using IODOSORB^o within a biofilm based approach, which follows the T.I.M.E. continuum, may improve patient outcomes.^{26,48}

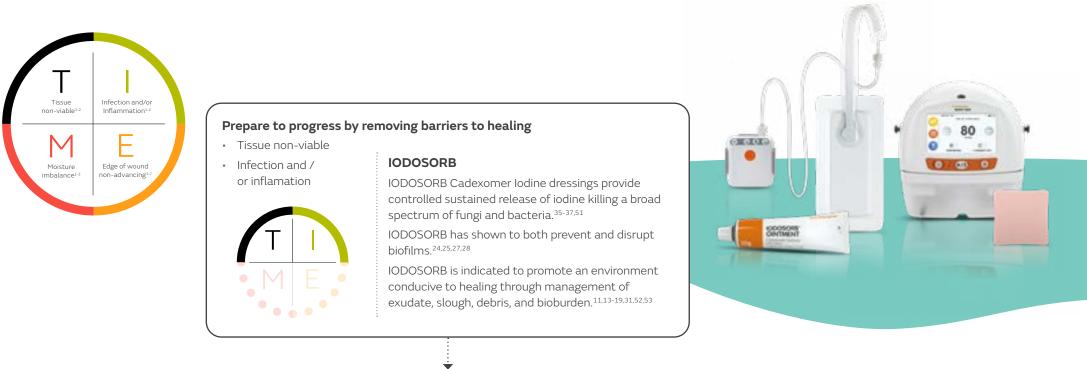

Progress to closure once barriers to healing have been removed

Moisture Imbalance

Edge of wound



PICO°

PICO Single Use Negative Pressure Wound Therapy

or

RENASYS[°]

RENASYS Negative Pressure Wound Therapy

ALLEVYN^o

Consider stepping down to ALLEVYN Foam Dressing when wound healing has reached an appropriate stage.

Preventing biofilm reforming⁵⁴ ACTICOAT[°]

ACTICOAT is a range of silver antimicrobial barrier dressings that rapidly kills bacteria in as little as 30 minutes. The silver ions released are extremely effective at killing planktonic bacteria, therefore can help to prevent biofilm re-forming.⁵⁴

IODOSORB^{\lambda} is available in a variety of formats and sizes

Туре		Size	Code	Qty
SOODLOWE +	IODOSORB Ointment	10g	66051240	4 Tubes
		20g	66051230*	2 Tubes
	IODOSORB Sheet Dressing	5g (6cm x 4cm)	66051330	5 Sheets
		10g (8cm x 6cm)	66051340*	3 Sheets
		17g (10cm x 8cm)	66051360*	2 Sheets
-	IODOSORB Powder	Зg	66051070*	7 Sachets

*Not available in New Zealand







IODOSORB with cadexomer smart bead technology is highly effective in the treatment of wounds with infection and biofilm^{12,26} IODOSORB is a dual-action wound management product that offers the benefits of a broadspectrum, sustained-release antimicrobial agent^{29,30} in combination with desloughing and fluid-handling properties.¹² IODOSORB anti-biofilm efficacy has been verified by independent data from the laboratory to the clinic^{.8,26,41,42} Its efficacy, resulting in a fast rate of healing, is also supported by a positive Cochrane review.⁴³

Sponsor contact details

 Smith & Nephew Pty Ltd
 Smith & Nephew Ltd

 Australia
 New Zealand

 T +61 2 9857 3999
 T +64 9 820 2840

 F +61 2 9857 3900
 F +64 9 820 2841

www.smith-nephew.com/australia www.smith-nephew.com/new-zealand 20452-anz V1. Published October 2019. ◊Trademark of Smith & Nephew All Trademarks acknowledged. ©2020 Smith & Nephew SN14782 REV0 For detailed product information, including indications for use, contraindications, precautions and warnings, please consult the product's applicable Instructions for Use (IFU) prior to use.

References

1. Lindholm C, Searle R. Wound management for the 21st century: combining effectiveness and efficiency. Int. Wound J. 13, 5–15 (2016). 2. Guest JF, et al. Health economic burden that different wound types impose on the UK's National Health Service. Int. Wound J. 14, 322–330 (2017). 3. Malone M, et al. The prevalence of biofilms in chronic wounds: a systematic review and meta-analysis of published data. J. Wound Care 26, 20–25 (2017). 4. Roche ED, et al. Increasing the presence of biofilm and healing delay in a porcine model of MRSA-infected wounds. Wound Repair Regen. 20, 537–43 (2012). 5. Schierle CF, De la Garza M, Mustoe TA, Galiano RD. Staphylococcal biofilms impair wound healing by delaying reepithelialization in a murine cutaneous wound model. Wound Repair Regen. 17, 354–9 (2009). 6. Zhao G, et al. Time course study of delayed wound healing in a biofilm-challenged diabetic mouse model. Wound Repair ... 20, 342–352 (2012). 7. Swanson T, Wolcott RD, Wallis H, Woodmansey EJ. Understanding biofilm in practice: a global survey of health professionals. J. Wound Care 26, 426-440 (2017). 8. Phillips PL, et al. Antimicrobial dressing efficacy against mature Pseudomonas aeruginosa biofilm on porcine skin explants. Int. Wound J. 469-483 (2013). doi:10.1111/iwj.12142. 9. Bjarnsholt T, et al. Silver against Pseudomonas aeruginosa biofilms. APMIS 115, 921-8 (2007). 10. Guest JF, Fuller GW, Vowden P. Diabetic foot ulcer management in clinical practice in the UK: costs and outcomes. Int. Wound J. 15, 43–52 (2018). 11. Skog E, et al. A randomized trial comparing cadexomer iodine and standard treatment in the out-patient management of chronic venous ulcers. Br. J. Dermatol. 109, 77–83 (1983). 12. Sundberg J, Pharm MS, Meller R, Se B, Pharm MS. A retrospective review of the use of cadexomer iodine in the treatment of chronic wounds. Wounds A Compend. Clin. Res. Pract. 9, 68–86 (1997). 13. Troëng T, Skog E, Arnesjö B, Gjöres JE, Bergljung L, Gundersen JEA. A randomised multicentre trial to compare the efficacy of cadexomer iodine and standard treatment in the management of chronic venous ulcers in out patients. in Cadexomer Iodine, (eds. Fox, J. & Fisher, H.) 43–50 (Schattauer Verlag, 1983). 14. Ormiston MC, Fox JA. Controlled trial of IIODOSORB^o. Br. Med. J. (Clin. Res. Ed). 291, 308–310 (1985). 15. Hansson C, et al. The effects of cadexomer iodine paste in the treatment of venous leg ulcers compared with hydrocolloid dressing and paraffin gauze dressing. Int. J. Dermatol. 37, 390–396 (1998). 16. Lindsay G, Latta D, Lyons KGB. A study in general practice of the efficacy of cadexomer iodine in venous leg ulcers treated on alternate days. Acta Ther. 12, 141–148 (1986). 17. Johnson A. A combative healer with no ill-effect. IODOSORB in the treatment of infected wounds. Prof. Nurse 7, 60, 62, 64 (1991). 18. Harcup JW, Saul PA. A study of the effect of cadexomer iodine in the treatment of venous leg ulcers. Br. J. Clin. Pract. 40, 360-4 (1986). 19. Laudanska H, Gustavson B. In-patient treatment of chronic varicose venous ulcers. A randomized trial of cadexomer iodine versus standard dressings. J. Int. Med. Res. 16, 428–35 (1988). 20. Hesler B. IODOSORB Powder wound model testing. 3 day cavity testing with ALLEVYN° GENTLE BORDER secondary dressing using horse serum at a flow rate modelling that of a moderately exuding wound. Smith&Nephew Data on File # DS.17.249.R. (2017). 21. Hesler B. IODOSORB Ointment/Gel wound model testing. 3 day cavity testing with ALLEVYN GENTLE BORDER secondary dressing using horse serum at a flow rate modelling that of a moderately exuding wound. Smith&Nephew Data on File DS.17.572.R. (2017). 22. Hesler B. IODOSORB IODOFLEX dressing wound model testing. 3 day cavity testing with ALLEVYN GENTLE BORDER secondary dressing using horse serum at a flow rate modelling that of a moderately exuding wound. Smith&Nephew Data on File # DS.17.247.R. (2017). 23. Akiyama H, Oono T, Saito M, Iwatsuki K. Assessment of cadexomer iodine against Staphylococcus aureus biofilm in vivo and in vitro using confocal laser scanning microscopy. J. Dermatol. 31, 529–34 (2004). 24. Fitzgerald DJ, et al. Cadexomer iodine provides superior efficacy against bacterial wound biofilms in vitro and in vivo. Wound Repair Regen, 25, 13–24 (2017), 25, Roche ED, et al. Cadexomer iodine effectively reduces bacterial biofilm in porcine wounds ex vivo and in vivo. Int. Wound J. 1–10 (2019), doi:10.1111/iwi.13080. 26. Malone M. et al. Effect of cadexomer iodine on the microbial load and diversity of chronic non-healing diabetic foot ulcers complicated by biofilm in vivo. J. Antimicrob. Chemother. 72, 2093–2101 (2017). 27. Vaughan J, Lumb H, Driffield, K. IODOFLEX dressings - disruption of a variety of micro-organisms grown in preestablished single and mixed species biofilms. Smith&Nephew Data on File #0804007. (2008). 28. Vaughan J, Lumb H, Driffield K. Testing of IODOFLEX dressings against a variety of micro-organisms grown in single and mixed species biofilms. Smith&Nephew Data on File #0804006. (2008). 29. Forest E. Antimicrobial activity of IODOSORB range against a broad spectrum of wound pathogens. Smith&Nephew Data on File #1801001. (2018). 30. Harrow J. A comparison of the antimicrobial activity of a cadexomer iodine dressing and a povidone iodine dressing. 6763/IODOSORB/TECHMON/GLOBAL/0404. (2009). 31. Moberg S, Hoffman L, Grennert ML, Holst A. A randomized trial of cadexomer iodine in decubitus ulcers. J. Am. Geriatr. Soc. 31, 462–465 (1983). 32. Holloway GA, Johansen KH, Barnes RW, Pierce GE. Multicenter trial of cadexomer iodine to treat venous stasis ulcer. West. J. Med. 151, 35–38 (1989). 33. Zhou LH, Nahm WK, Badiavas E, Yufit T, Falanga V. Slow release iodine preparation and wound healing: in vitro effects consistent with lack of in vivo toxicity in human chronic wounds. Br. J. Dermatol. 146, 365–74 (2002). 34. Forest, E. Antimicrobial activity of IODOSORB range in a 3 day repeat challenge model. Smith&Nephew Data on File #1801002. V2. (2018). 35. Hesler B. Release of iodine from IODOSORB/IODOFLEX Dressing into 0.9% saline solution over a three day period. Smith&Nephew Data on File # DS.18.026.R. (2018). 36. Hesler B. Release of iodine from IODOSORB Powder into 0.9% saline solution over a three day period. Smith&Nephew Data on File # DS.18.024.R. (2018). 37. Hesler B. Release of iodine from IODOSORB Ointment into 0.9% saline solution over a three day period. Smith&Nephew Data on File # DS.18.025.R. (2018). 38. Hesler B. IODOSORB Powder wound model testing to investigate colour loss of the product over the course of a 3 day period. Data on file # DS.17.594.R. (2017). 39. Hesler B. IODOSORB/IODOFLEX Dressing wound model testing to investigate colour loss of the product over the course of a 3 day period. Data on file # DS.17.596.R. (2017). 40. Hesler B. IODOSORB ointment/gel wound model testing to investigate colour loss of the product over the course of a 3 day period. Data on file # DS.17.596.R. (2017). 41. Oates JL, Phillips CD, Wolcott R, Woodmansey E. Effect of a cadexomer iodine wound dressing on a chronic wound multi-species biofilm model with comparison to a silver hydrofiber antibiofilm dressing. in SAWC Atlanta 1 (2016). 42. Schultz G, Yang Q. Microbicidal effects of three daily treatments of a Carboxymethylcellulose silver dressing or a Cadexomer lodine gel on mature bacterial biofilms grown on pig skin explants. in WUWHS Florence 1 (2016). 43. O'Meara S, et al. Antibiotics and antiseptics for venous leg ulcers. Cochrane database Syst. Rev. 1, CD003557 (2014). 44. Nherera LM, Woodmansey E, Trueman P, Gibbons GW. Estimating the clinical outcomes and cost differences between standard care with and without cadexomer iodine in the management of chronic venous leg ulcers using a Markov model. Ostomy. Wound. Manage. 62, 26–40 (2016). 45. Ayello EA, et al. International consensus. Appropriate use of silver dressings in wounds. An expert working group consensus. Wounds Int. 1–24 (2012). 46. Wolcott RD, et al. Chronic wounds and the medical biofilm paradigm. J. Wound Care 19, 45–6, 48–50, 52–3 (2010). 47. Schultz G, et al. Consensus guidelines for the identification and treatment of biofilms in chronic nonhealing wounds. Wound Repair Regen. 25, 744–757 (2017). 48. Malone M, Schwarzer S. T.I.M.E. to say goodbye to non-healing chronic wounds. A case series of diabetic foot ulcer management. Smith & Nephew case series. (2019). 49. Schultz GS, et al. Wound bed preparation: a systematic approach to wound management. Wound Repair Regen. 11 Suppl 1, S1-28 (2003). 50. Moore Z, et al. TIME CDST: an updated tool to address the current challenges in wound care 28, 154–161 (2019). 51. Forest E. Antimicrobial activity of IODOSORB range against a broad spectrum of wound pathogens, within 30 minutes. Smith&Nephew Data on File #1801003. (2018). 52. Schwartz JA, et al. A prospective, non comparative, multicenter study to investigate the effect of cadexomer iodine on bioburden load and other wound characteristics in diabetic foot ulcers. Int. Wound J. 10, 193–9 (2013). 53. Danielsen L, Cherry GW, Harding K, Rollman O. Cadexomer iodine in ulcers colonised by Pseudomonas aeruginosa. J. Wound Care 6, 169–172 (1997). 54. Driffield K, Woodmansey E, Floyd H. The use of silver-containing dressings to prevent biofilm formation by single and mixed bacterial flora. in SAWC (2007).